MI-COD

MSS INDIA- Case Of the Day



30/09/2024

**Case contributor- Dr. Chidambaranathan,
Dr. Swathi Kiran**

Musculoskeletal Society of India (MSS) &
Indian Journal of Musculoskeletal Radiology
(IJMSR), the official publication of MSS India

For MICOD case archives visit
<https://www.indianmss.org/>

*Authentic source of MSK
Radiology*

For daily MSK radiology updates, follow us on



@MSKSocietyIn
dia
@IJMSR_MSSin

@indiams
k
@IJMS



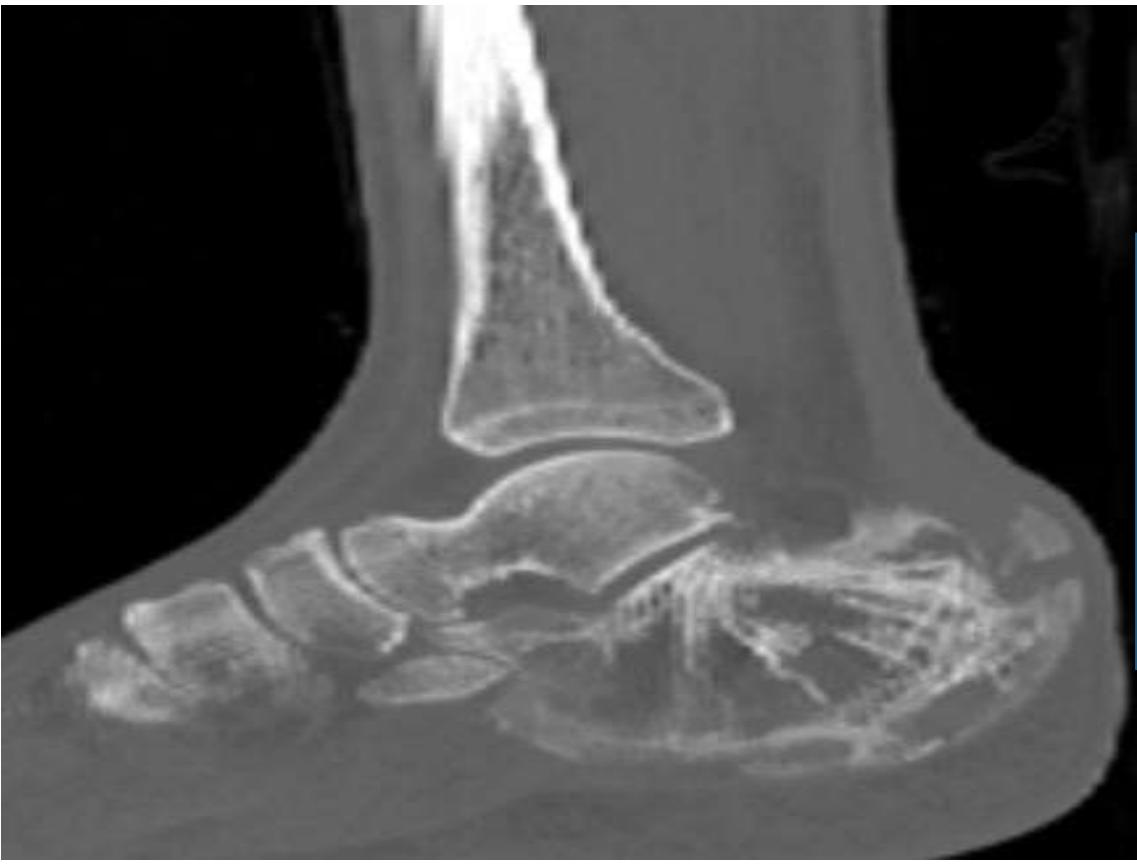

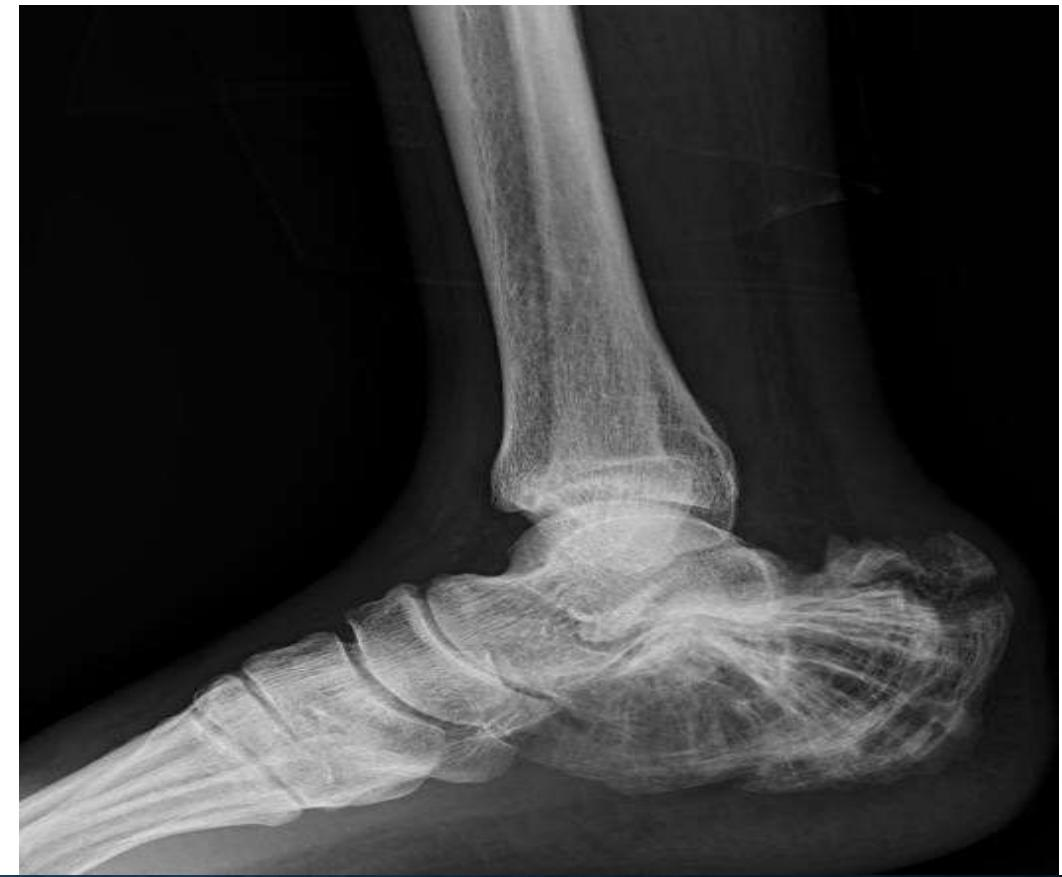

**65/ MALE WITH HISTORY OF RIGHT ANKLE PAIN FOR 2
YEARS.
NO TRAUMA.**

